Adult of Ascaris lumbercoides

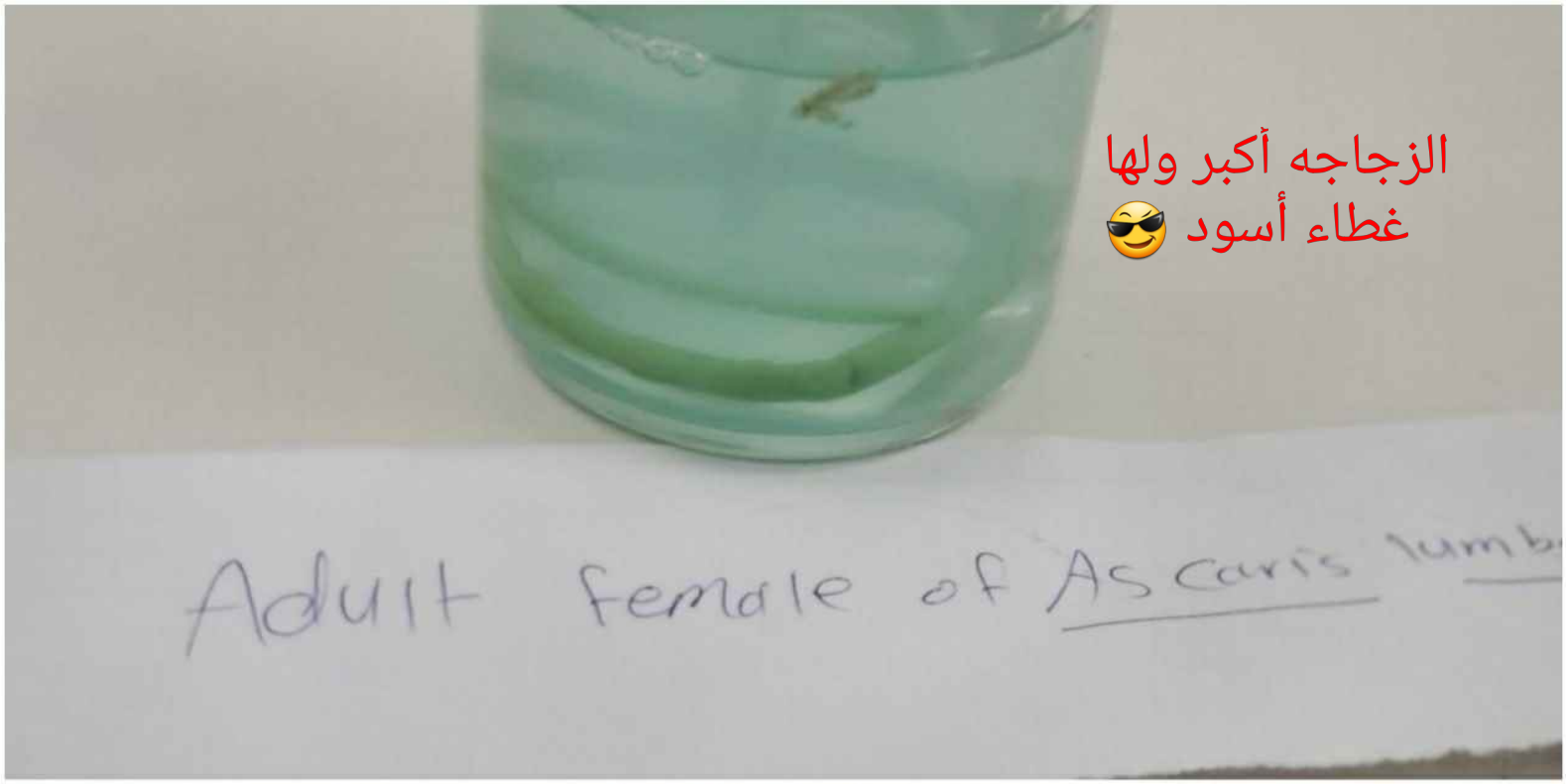
الزجاجه أكبر ولها
غطاء أسود 😎
Adult female of Ascaris lumb

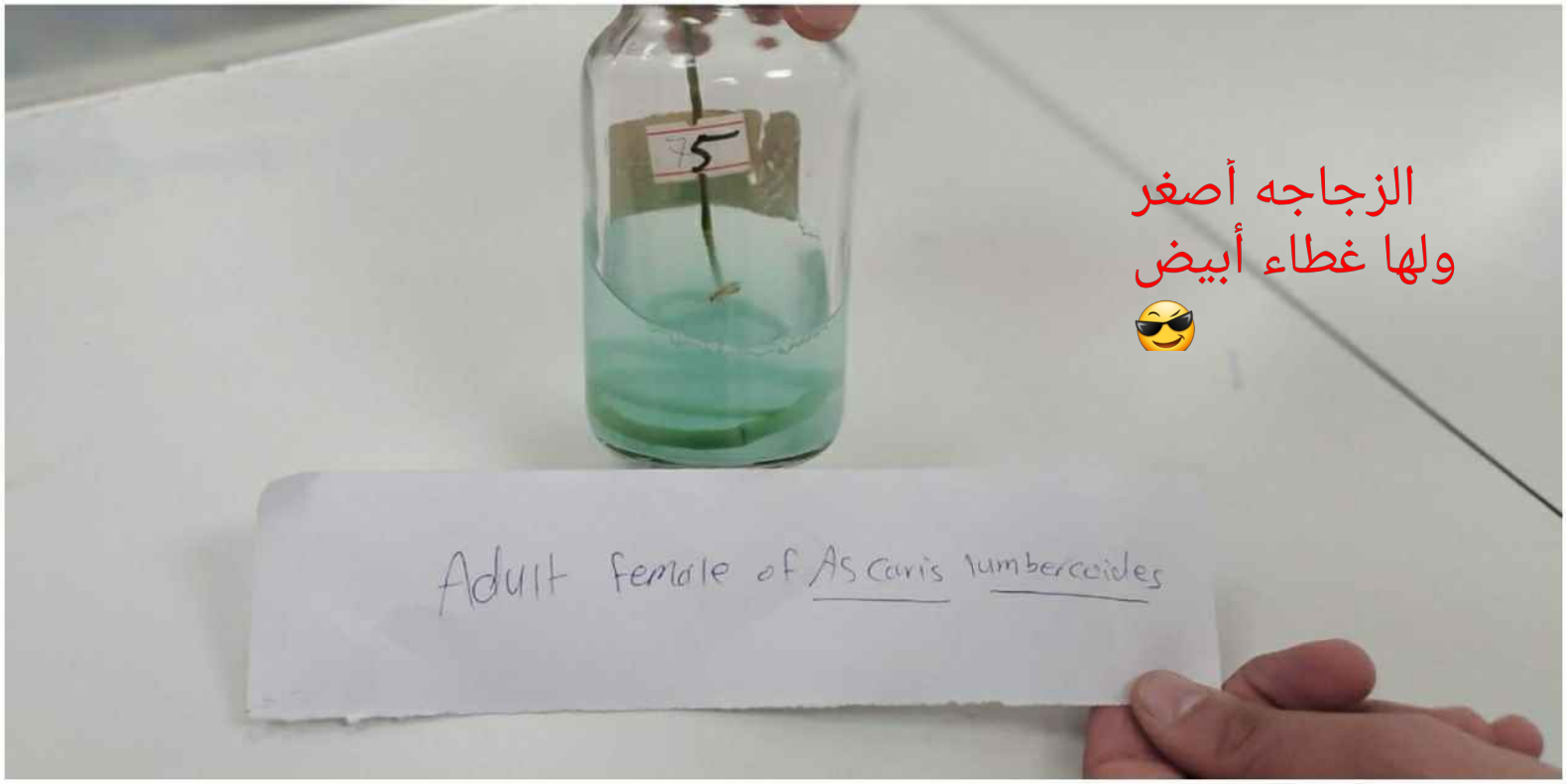
الزجاجه أصغر
ولها غطاء أبيض
😎
Adult female of Ascaris lumbercoides

Adult male of Ascaris lumbercoides

Adult female of Ascaris lumbercoides
Adult male of Ascaris lumbercoides

3)

A. Identify.

B. The vector for this parasite is-------.

C. The infective stage of this parasite is--------.

Amastigotes of Leishmania species

Entamoeba histolytica - Trophozoite
ingests - ab RBCs

Pseudocyst of Toxolpasma gondii

(Tach

E.Coli
Cyst

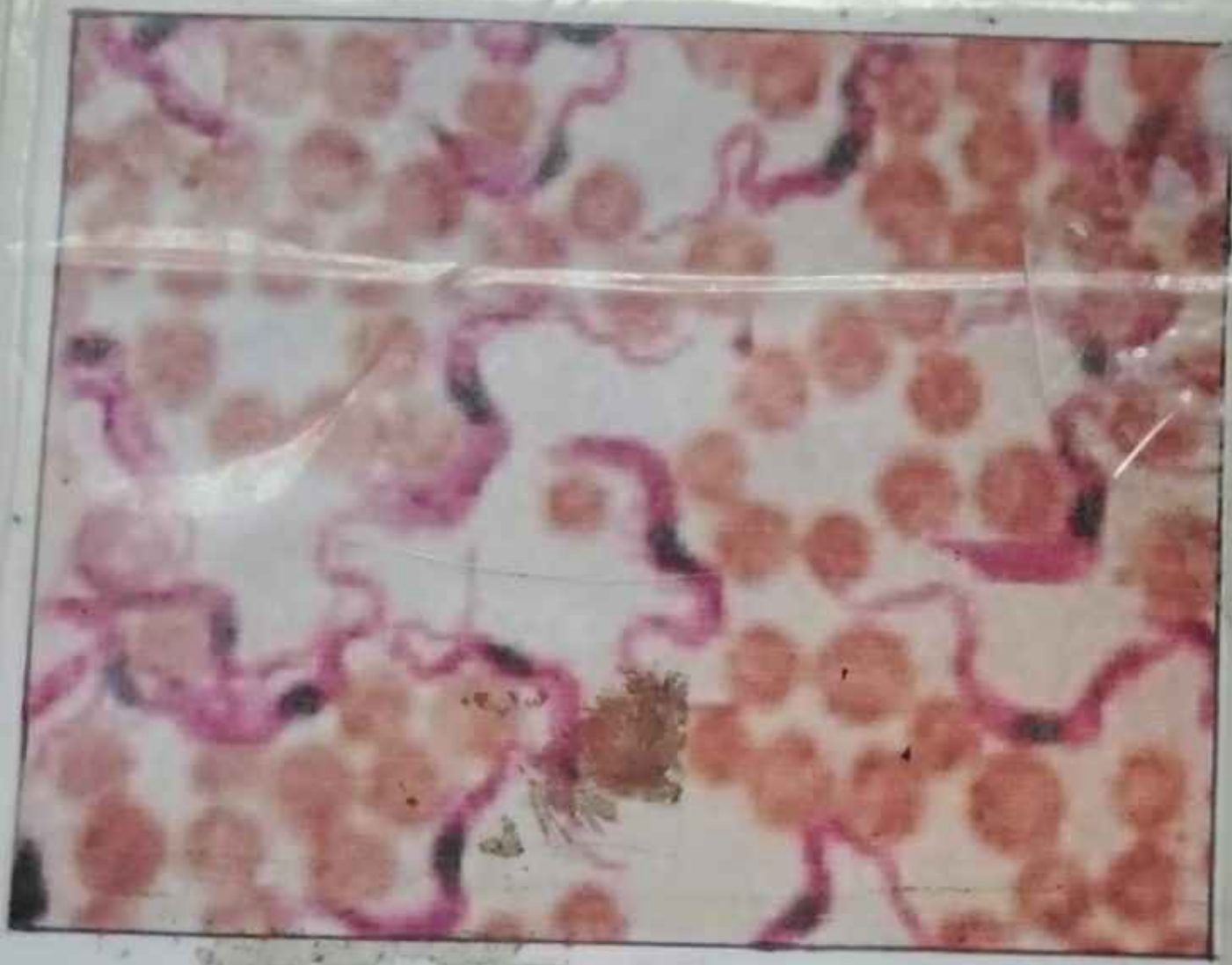

Trypomastigotes (Trypanosoma form)

of Trypanosoma species

Giardia lamblia

Trophozoite

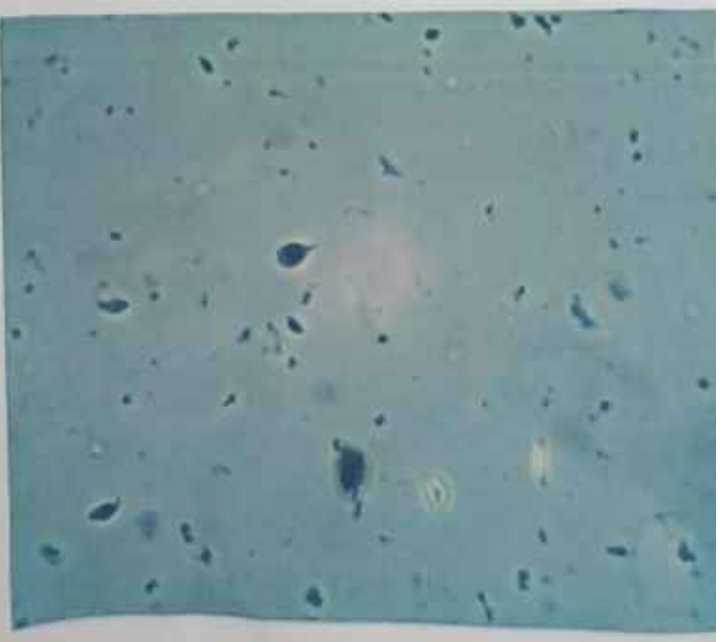

(10)

Gametocyte
of
P. Falciparm.

Oocyst of *Toxoplasma gondii*

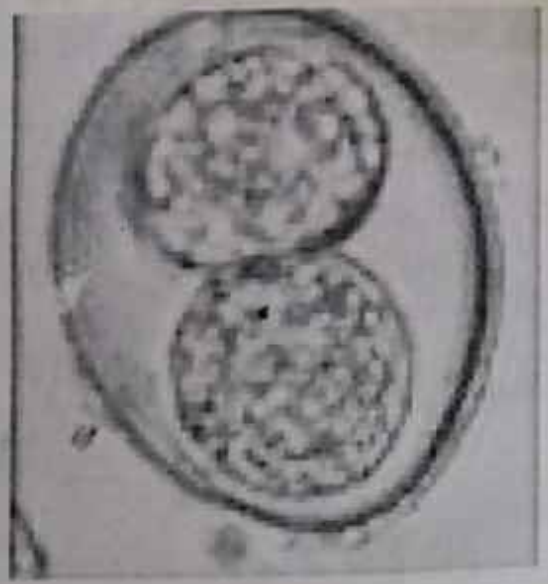

Entamoeba coli - cyst (mature cyst)

more than (4) nuclei.

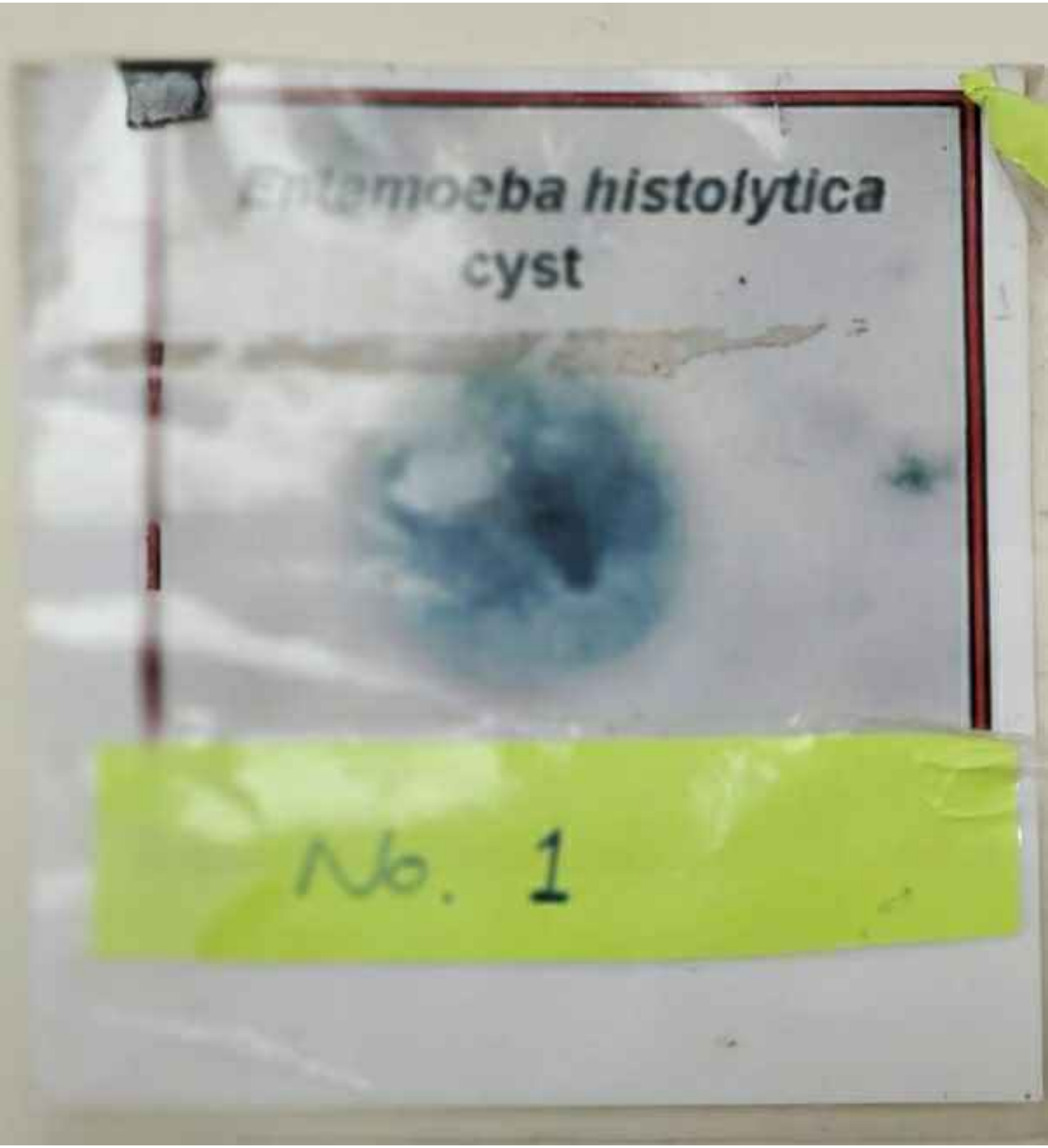
Entamoeba histolytica
cyst
No. 1

صوره للمقارنه

الفرق في اللون ابرز ميزه 😎

Entamoeba histolytica - Trophozoite ingests more than (5) RBCs.

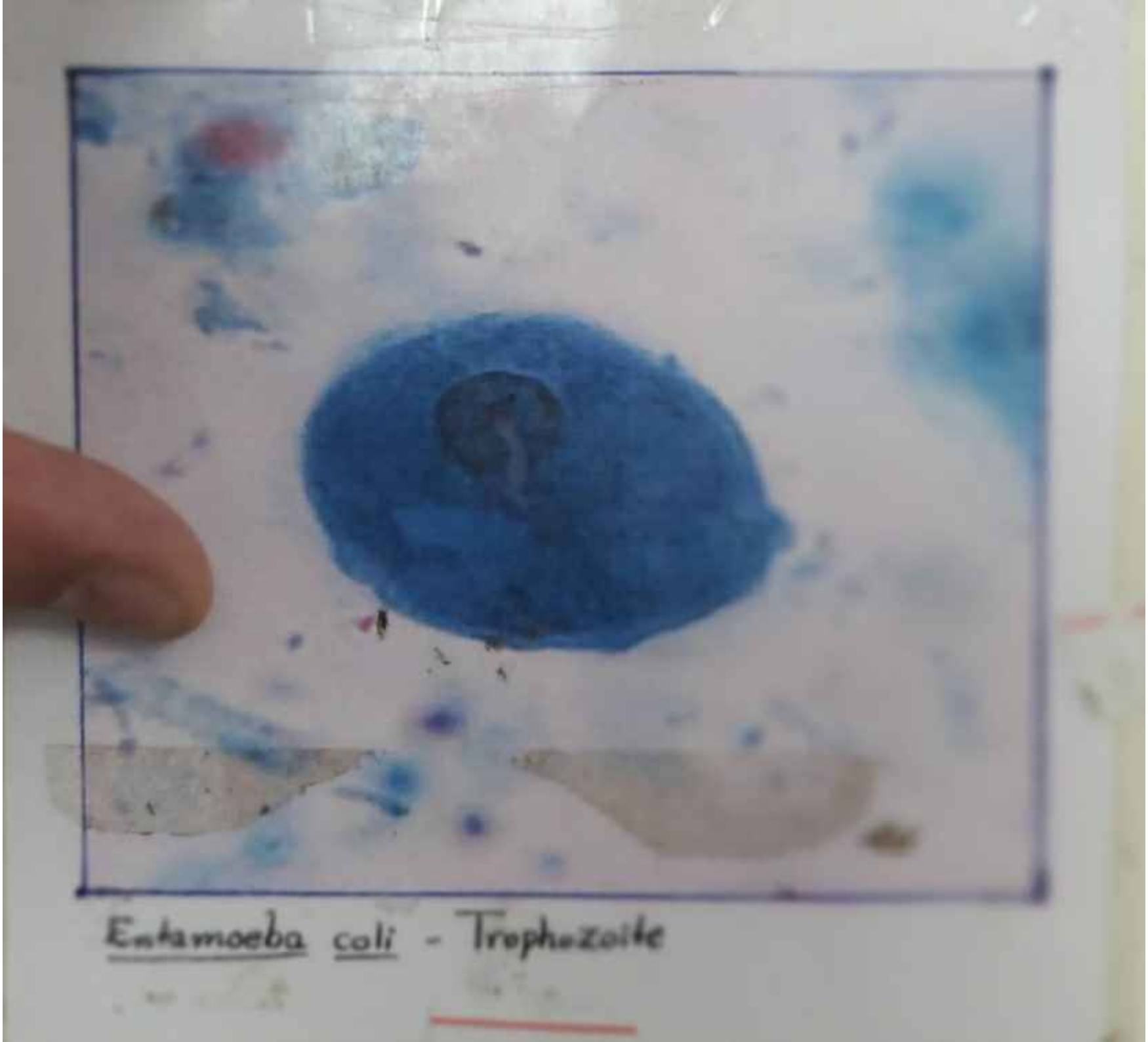

Entamoeba coli - Trophozoite

صوره للمقارنه 🤓

صوره للمقارنه 🤓

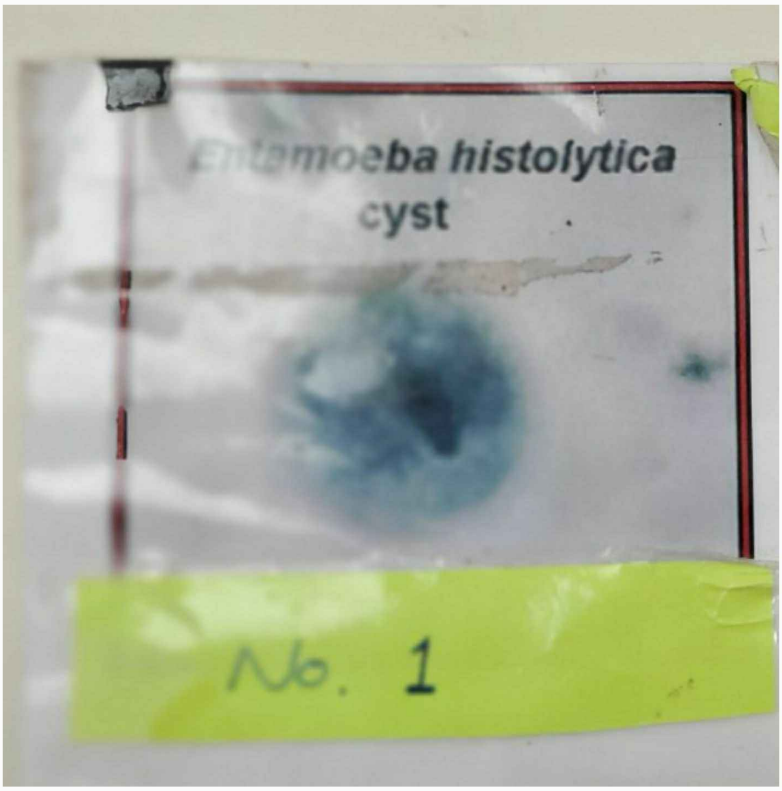

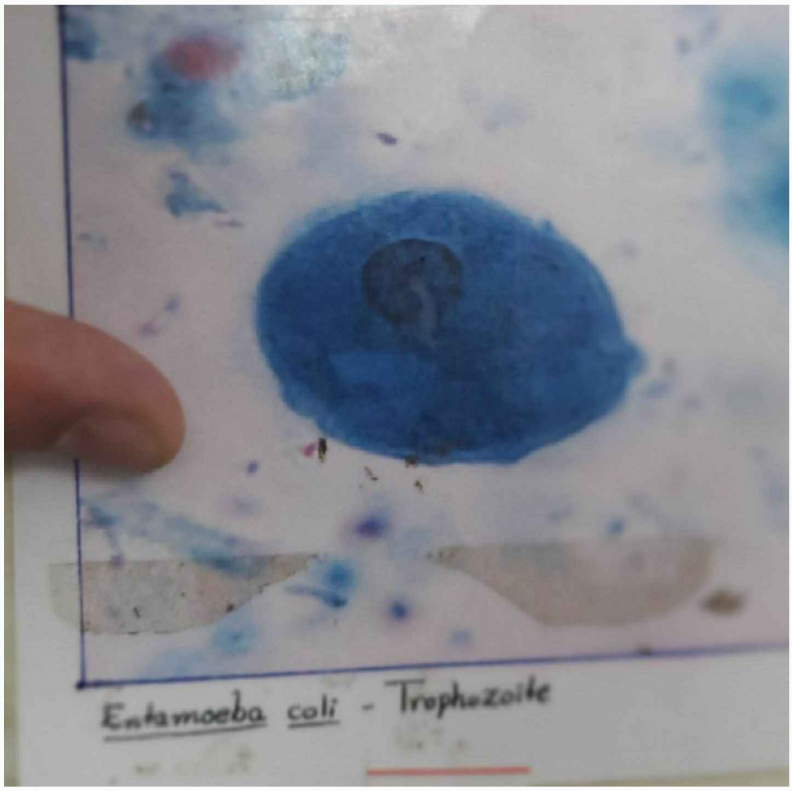

True cyst of Toxoplasma gondii

(Bradyzoites inside the true cyst)In Muscle tissue

True cyst of Toxoplasm

Tachyzoites of Toxoplasma gondii

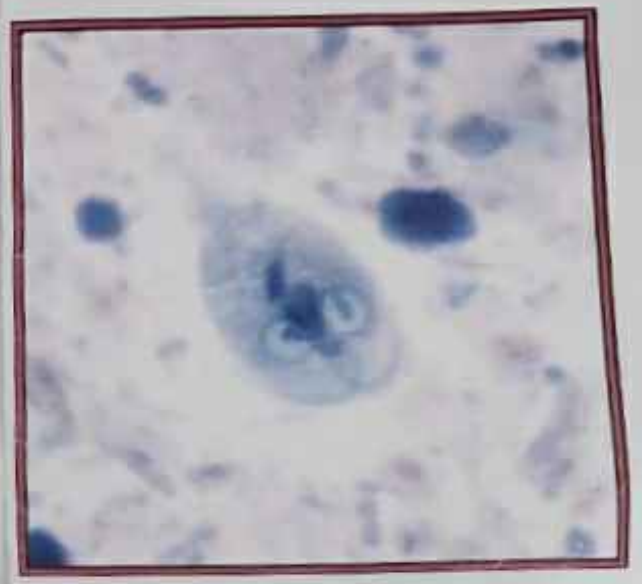

3-

A)Identify ? •

B)The diagnostic stage for this ptotozoa are -------- , and --------,

Entamoeba coli (Mature cyst)

contain more than

(4) nuclei.

PATHPEDIA.COM
Ring of plasmidium.falsiparm

Giardia Lamblia - gut.

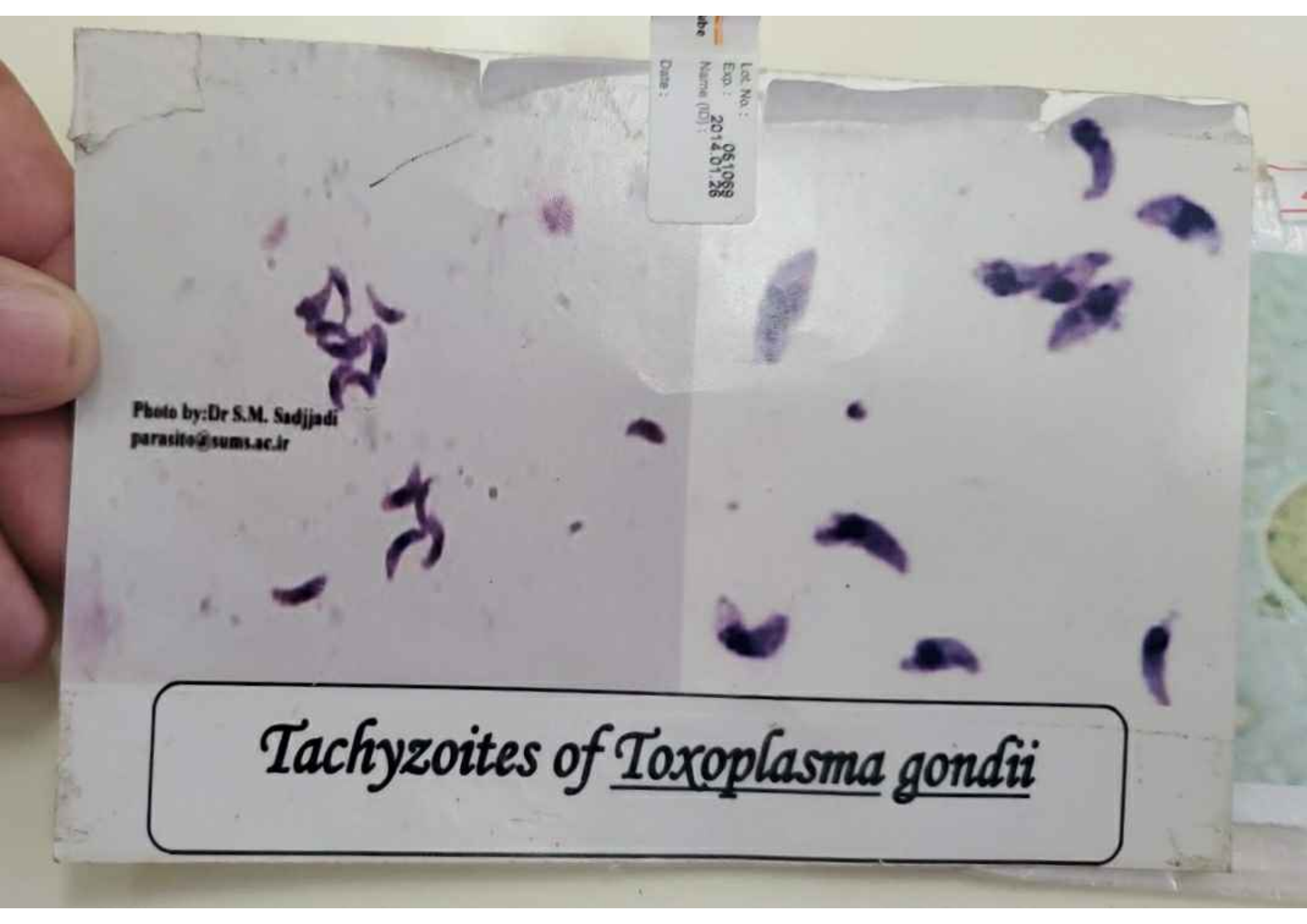
Lot. No.:
Exp.:
Name (ID):
Date:
061069
2014.01.26
Photo by:Dr S.M. Sadjjadi
parasite@sums.ac.ir
Tachyzoites of Toxoplasma gondii

Promastigote of Leishmania spp

(by P.W. Pap
Entamoeba histolytica
trophozoite
Trophozoite of
Entamoeba histolytica
B
Entamoeba histolytica
cyst
No. 1
Immature Cyst of
Entamoeba histolytica

Trophozoite
of
Trichomonas
Vaginalis

Series 150

Eggs of Enterobius Vermicularis

Egg of Trichuris Trichiuria

Egg of Ascaris lumbricoides

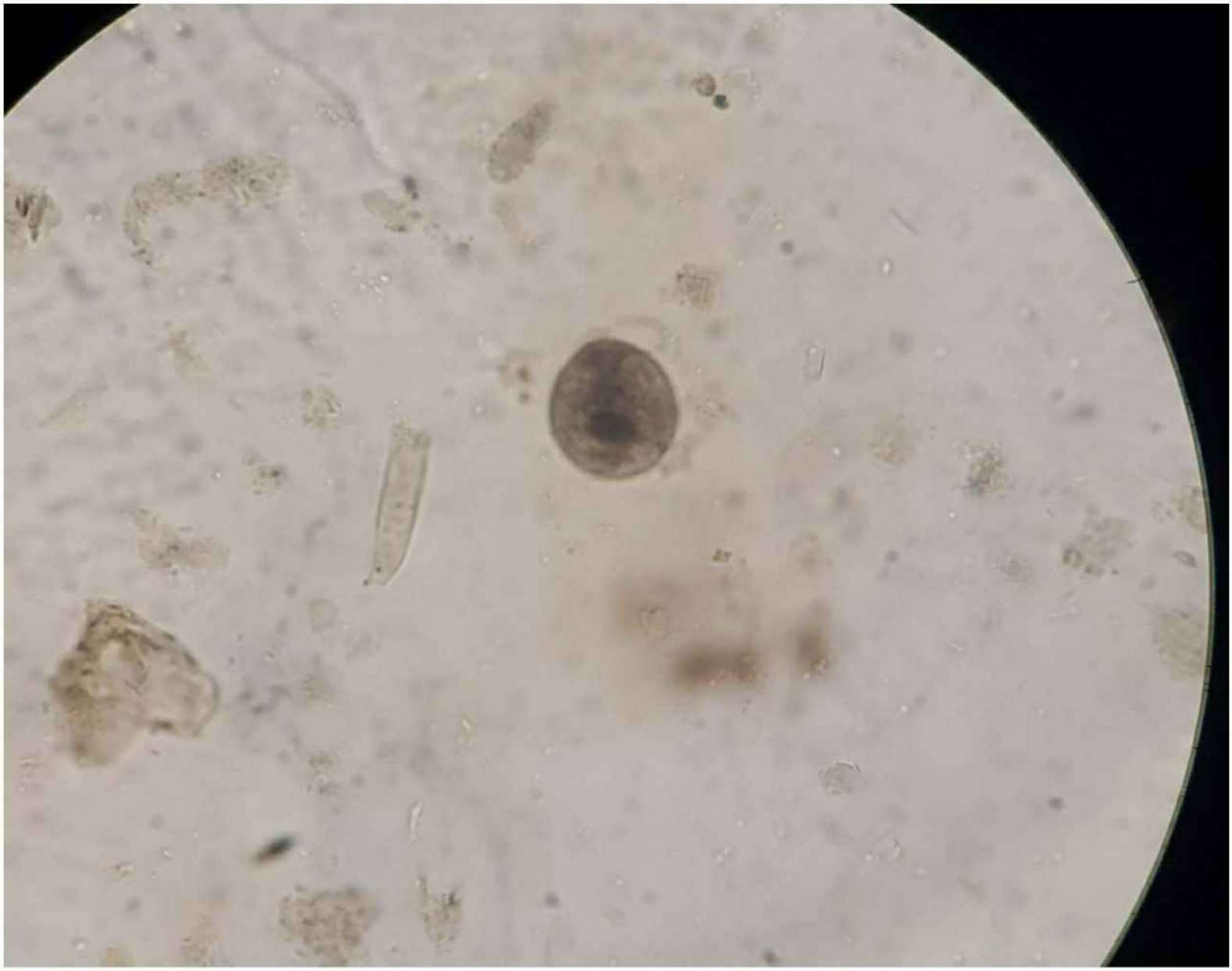

Cyst of Balantidium Coli.

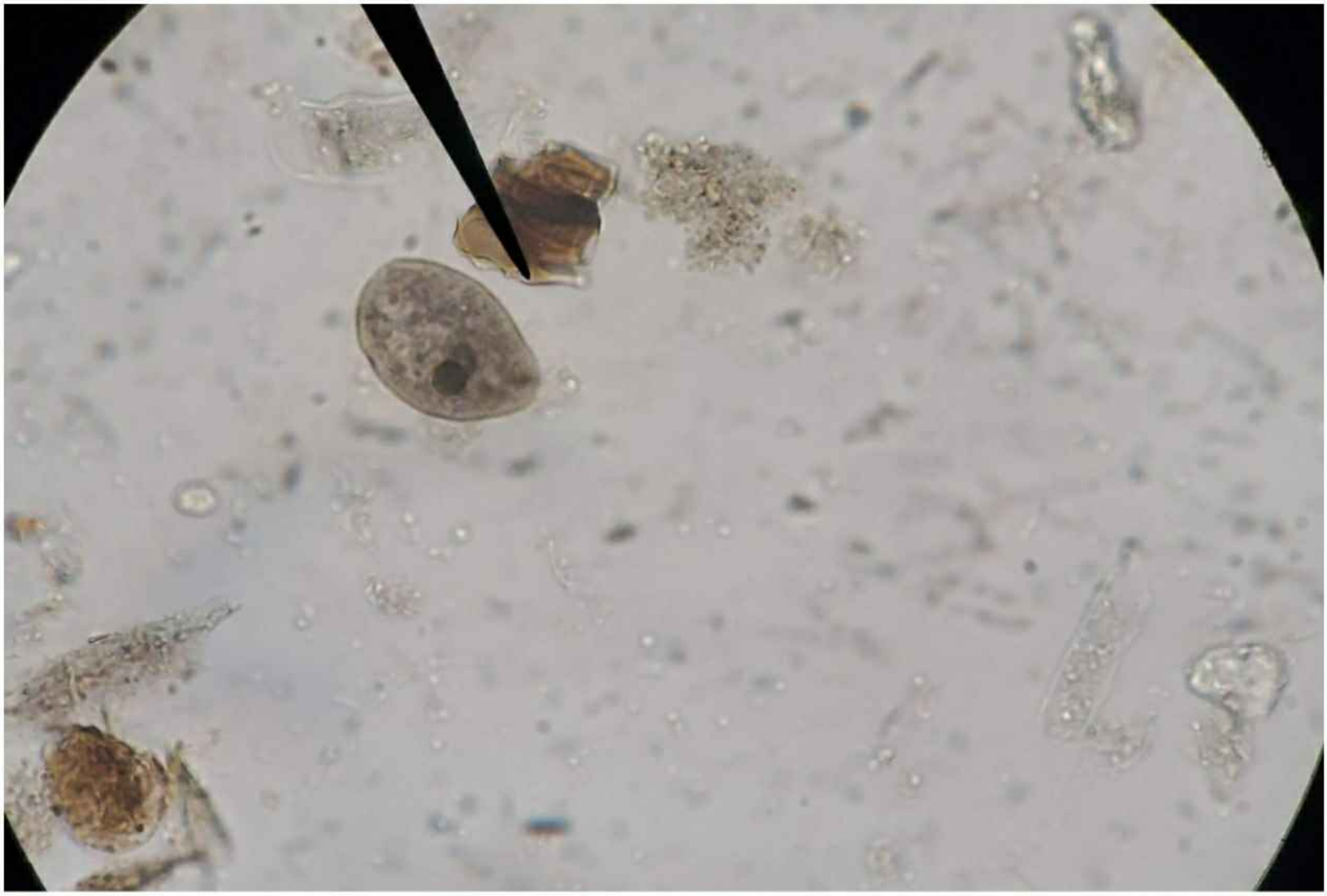

Trophozoite of Balantidium Coli

Egg of Hook Worm

Egg of Hook worm

Adult Femal of Trichuris Trichura

Adult male of Trichuris Trichiura

Adult Female of Enterobius Vermicularis

Adult Female of Enterobius vermicularis

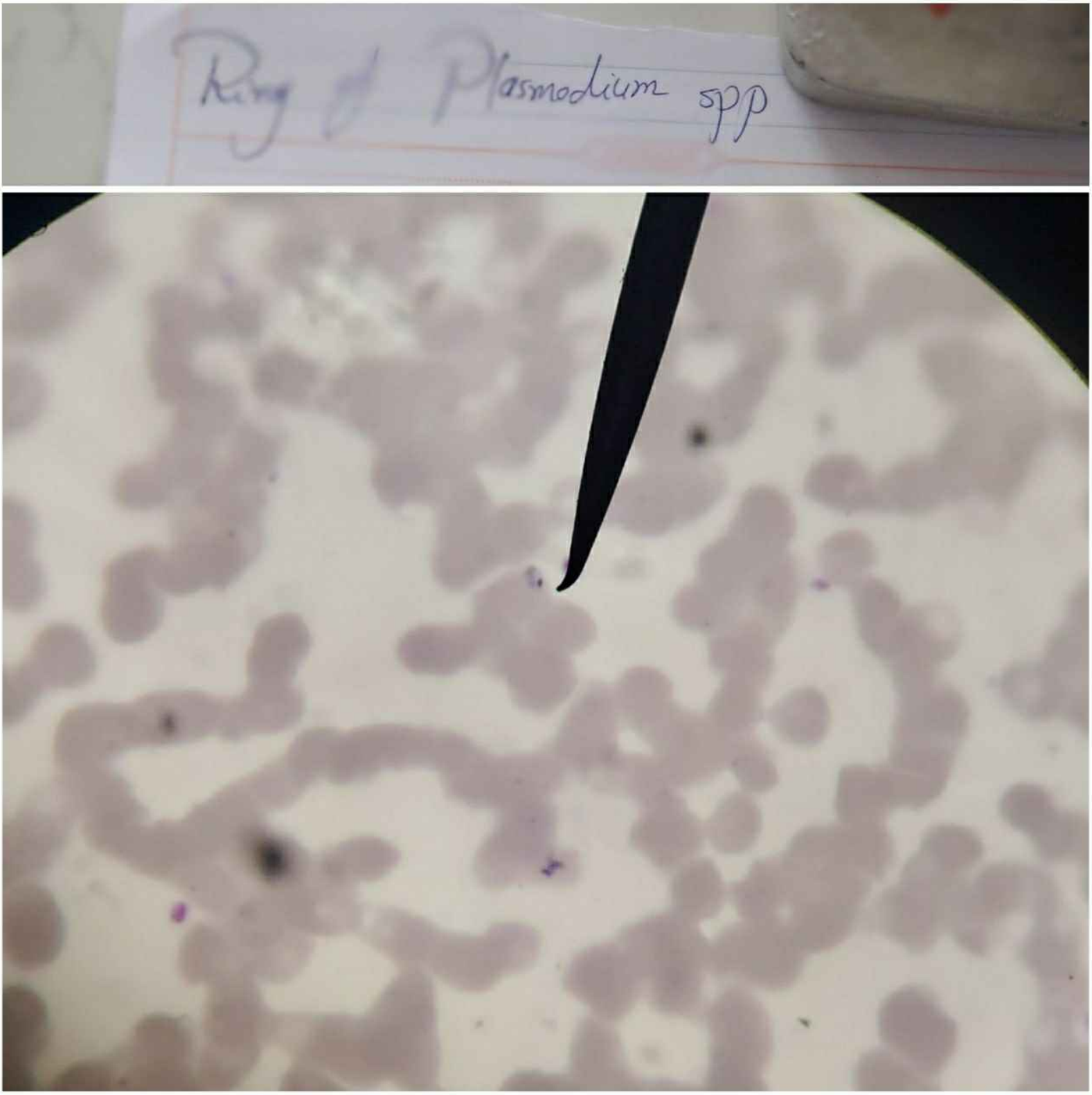
Ring of Plasmodium spp

Ring stage of Plasmodium spp

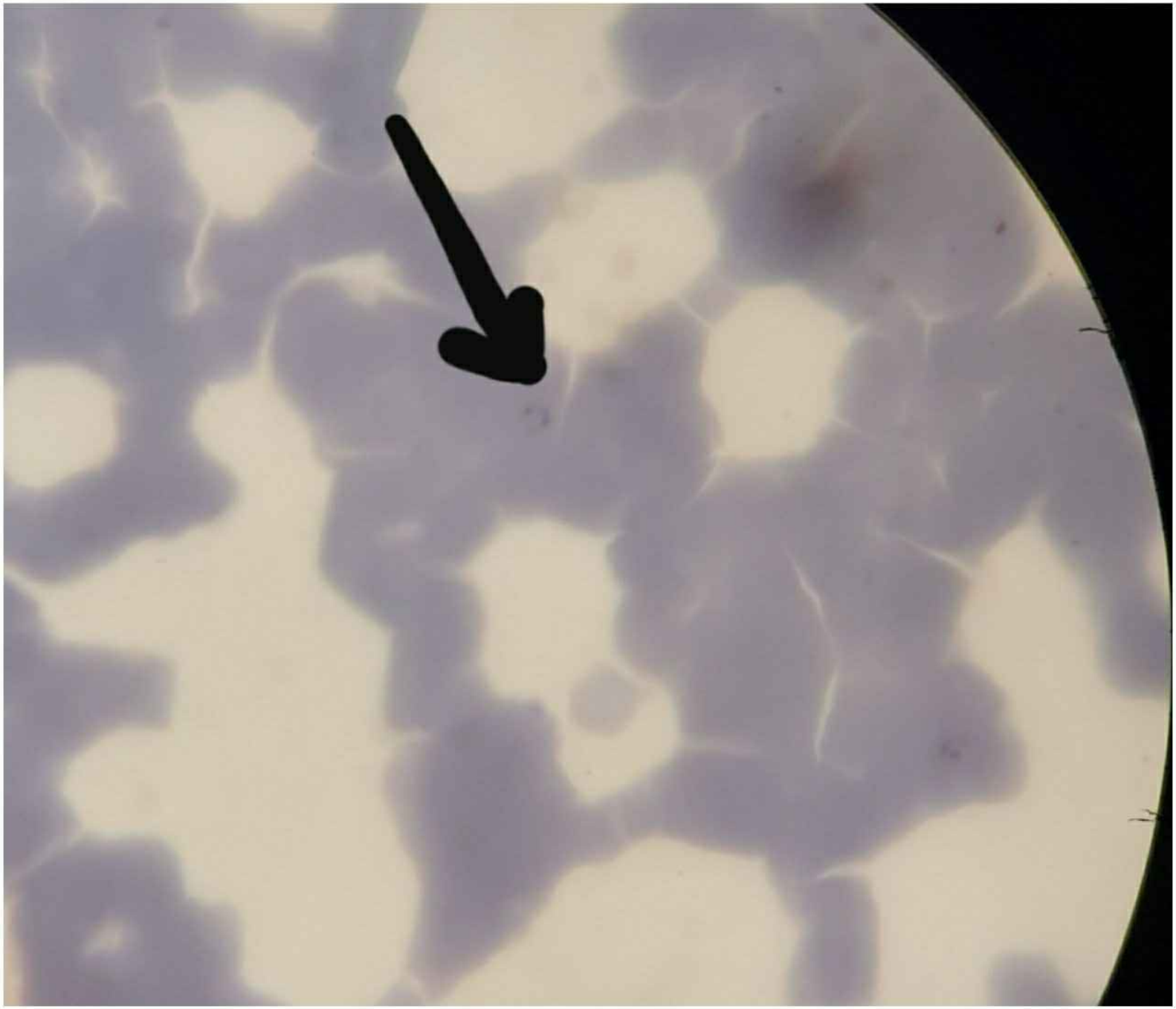

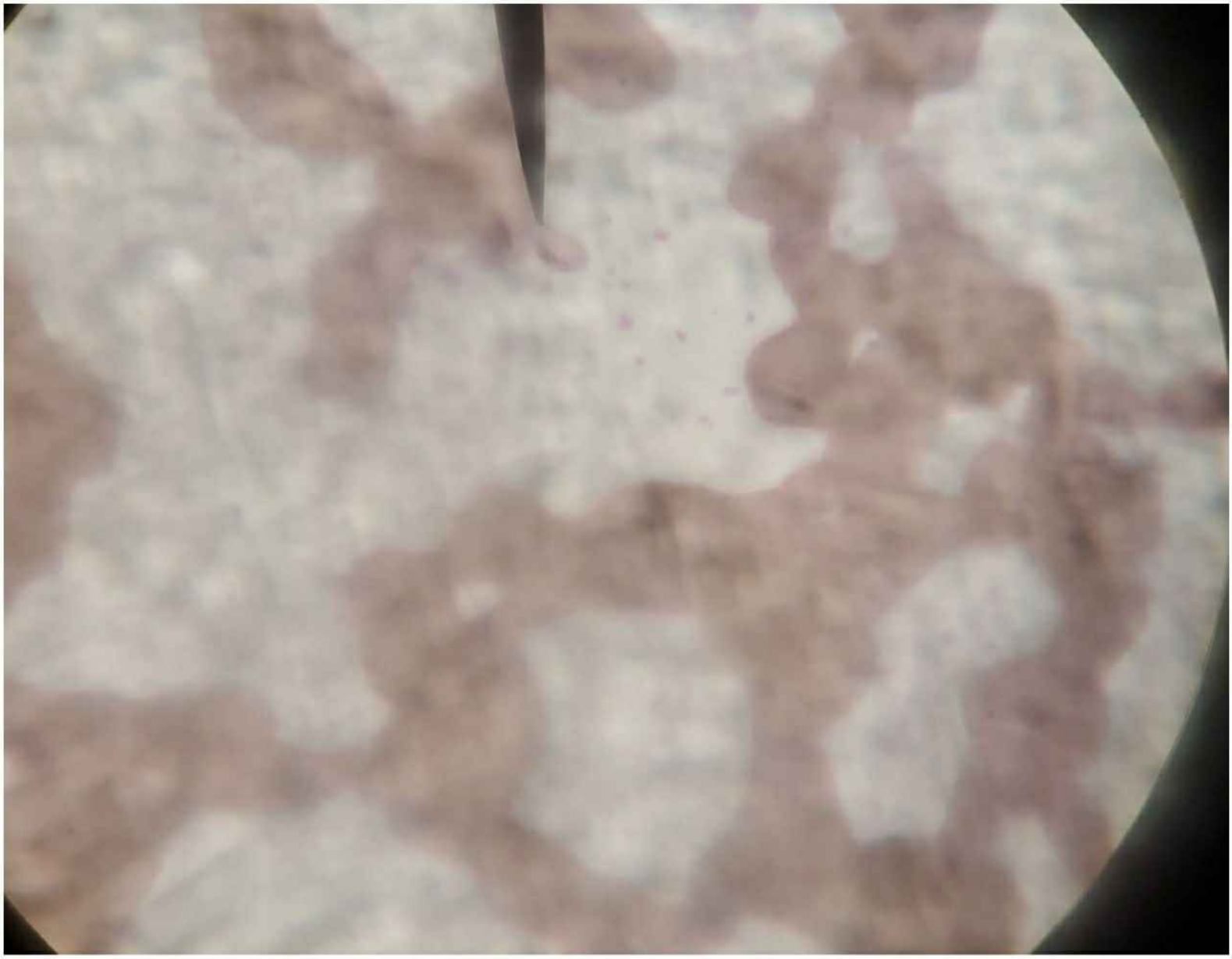

Gametocyte of Plasmodium falciparum

banana shape

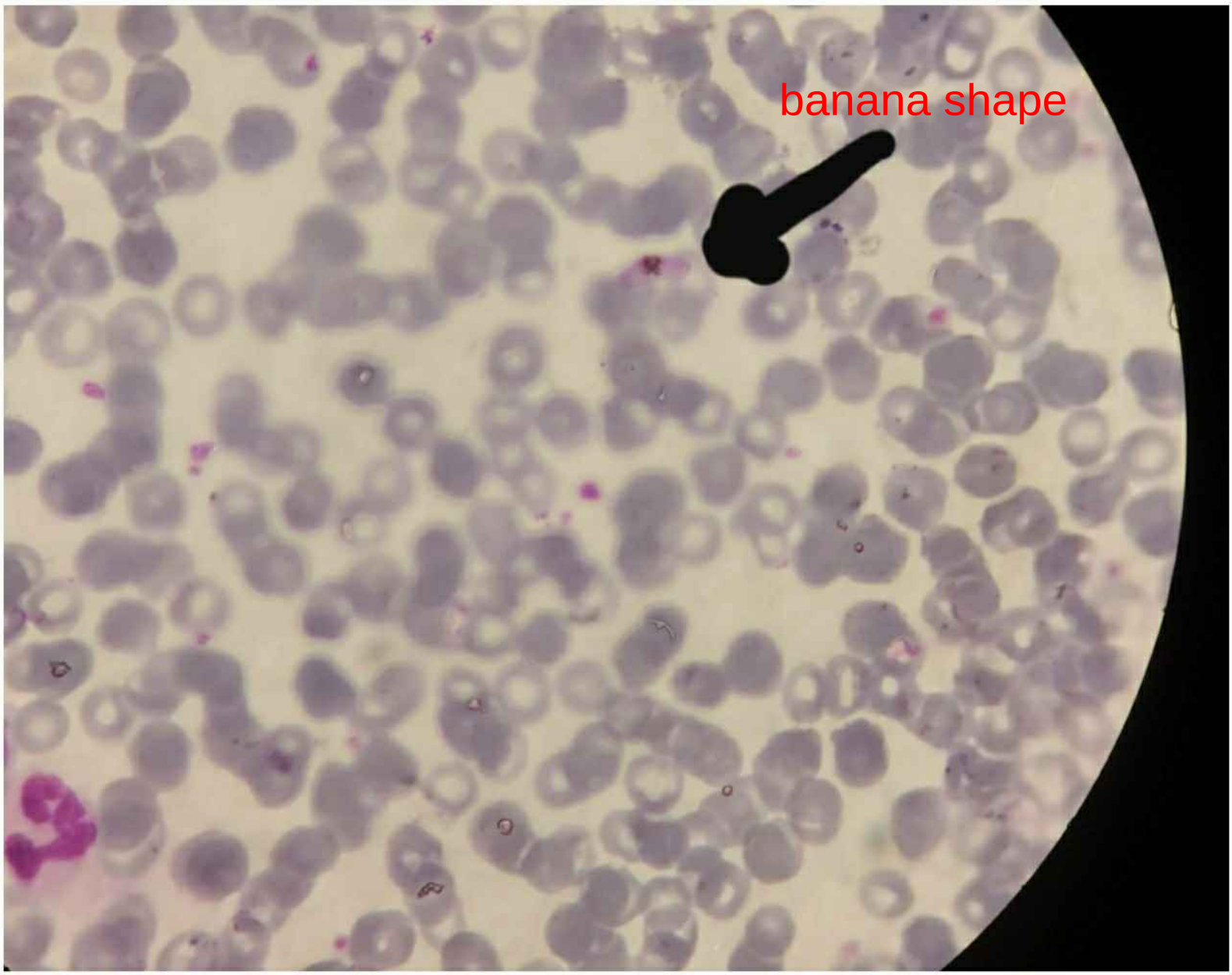

Gametocyte of Plasmodium falciparum

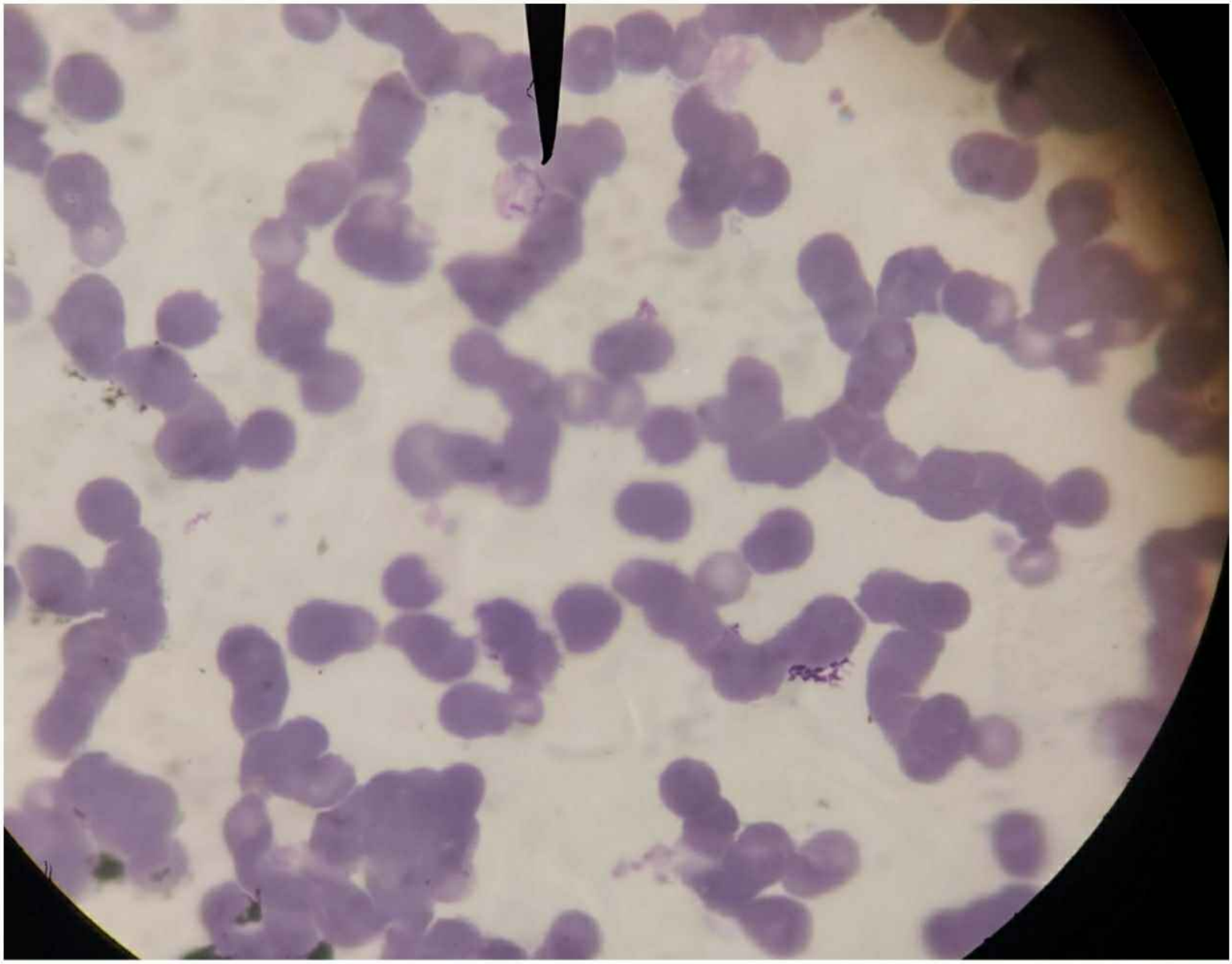

Gametocyte of Plasmodium vivax

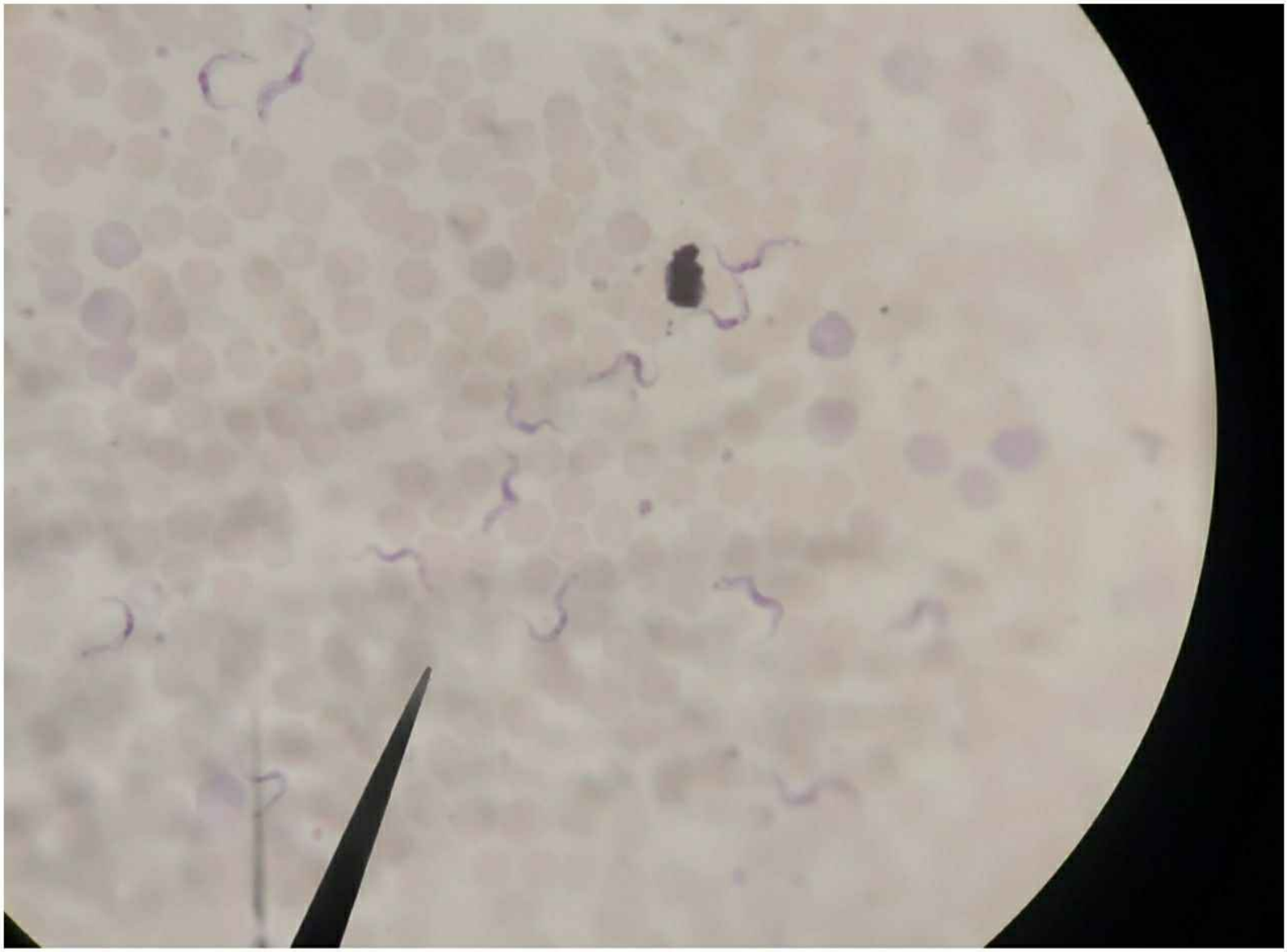

Trypomastigotes (Trypanosoma form)
of Trypanosoma species

Amastigotes of Leishmania species

Amastigotes of Leishmania species

3)

Adult Female of Hook worm

Adult male of Hook worm

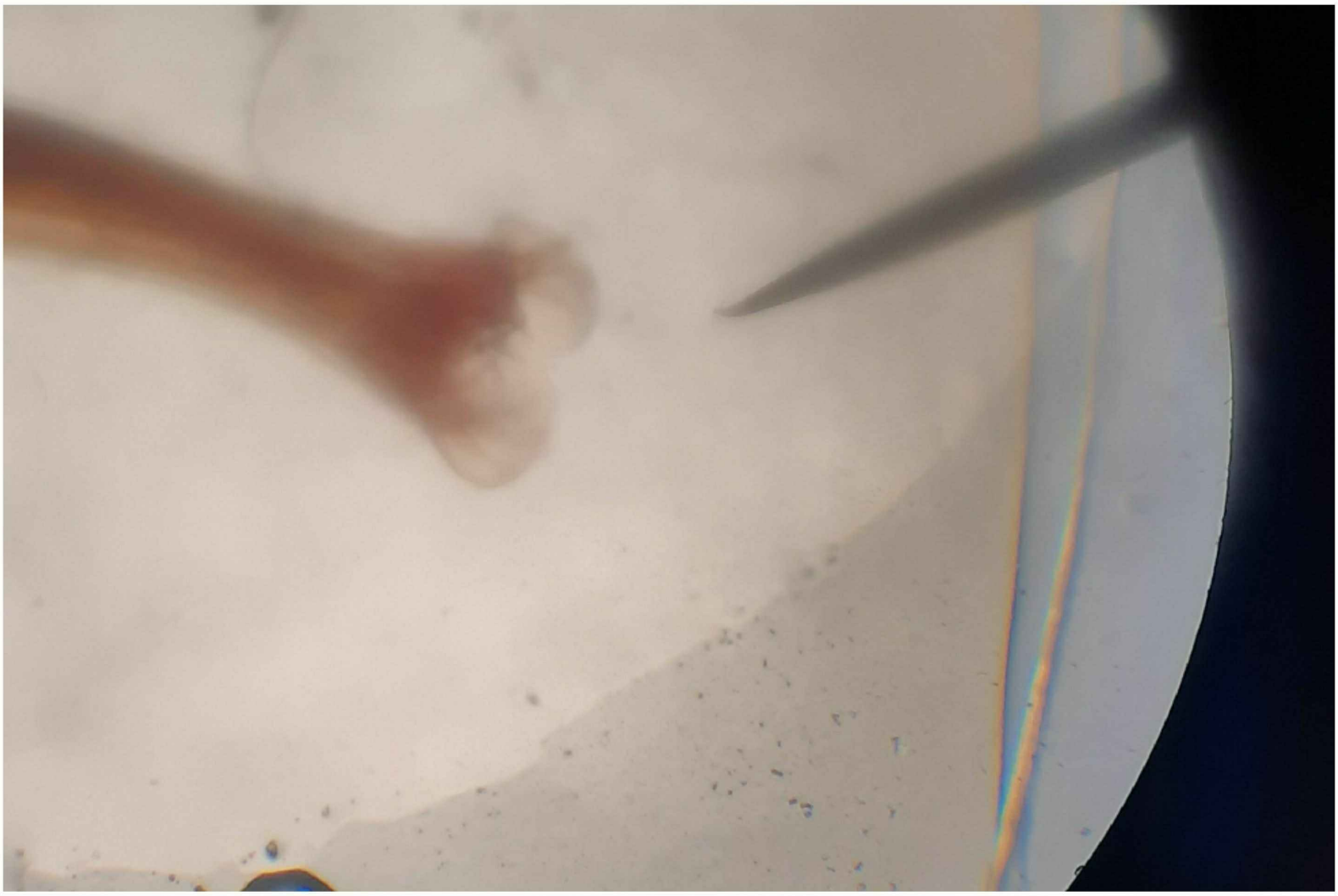

Adult male of Hook worm

(Bursa)

Buccal capsule of Hook worm

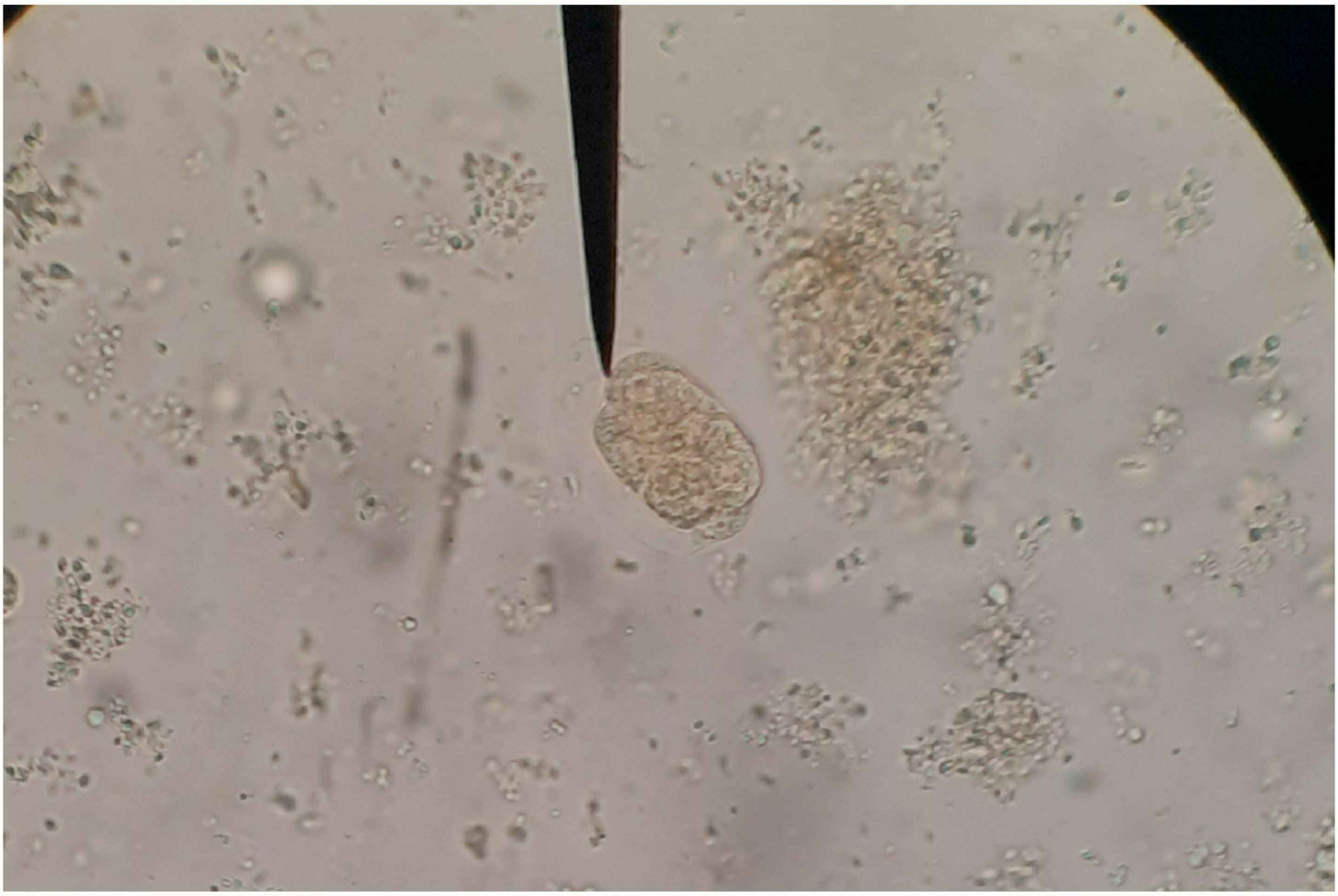

Egg of Hook Worm

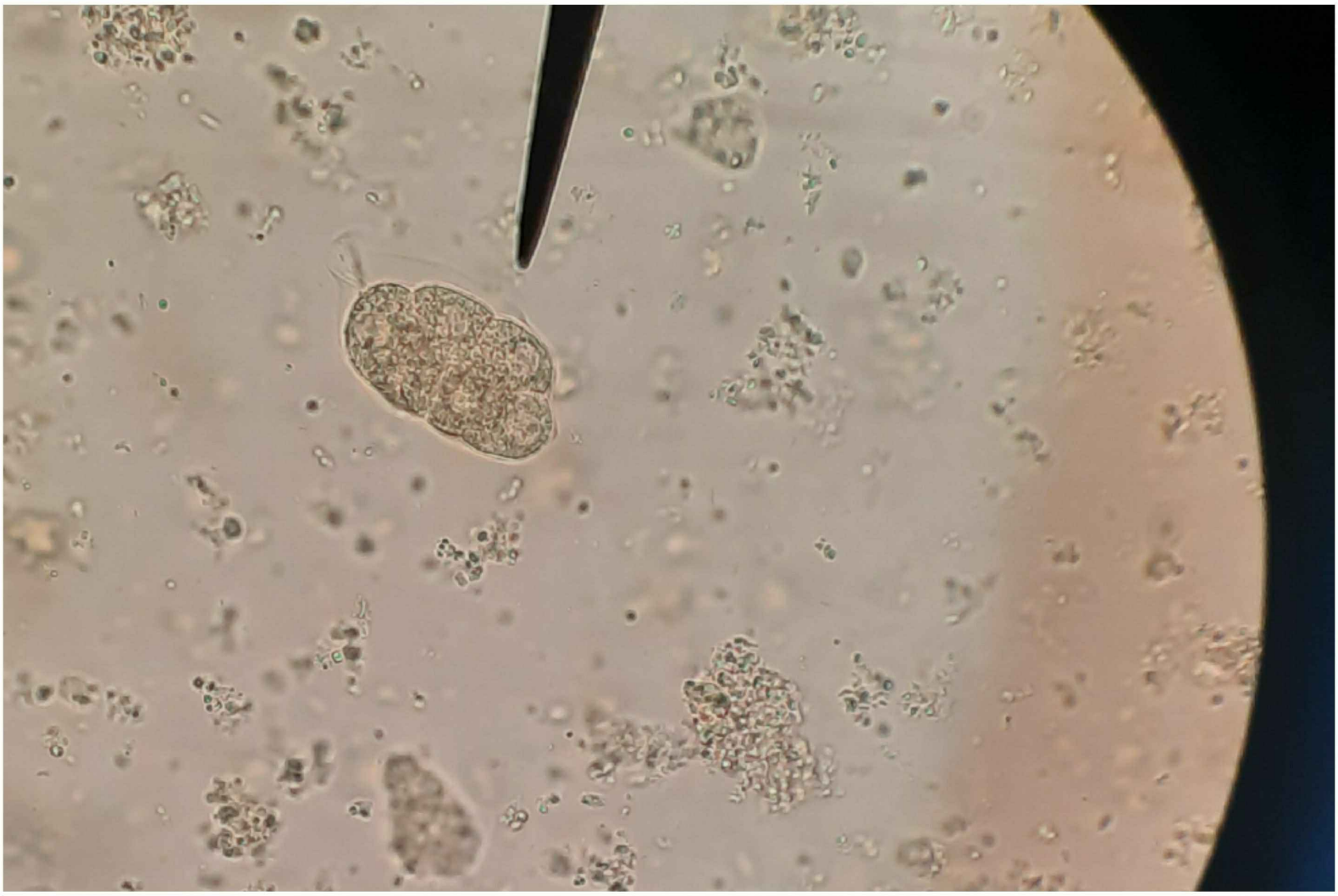

Egg of Hook Worm

Amastigote of *Leishmania* species

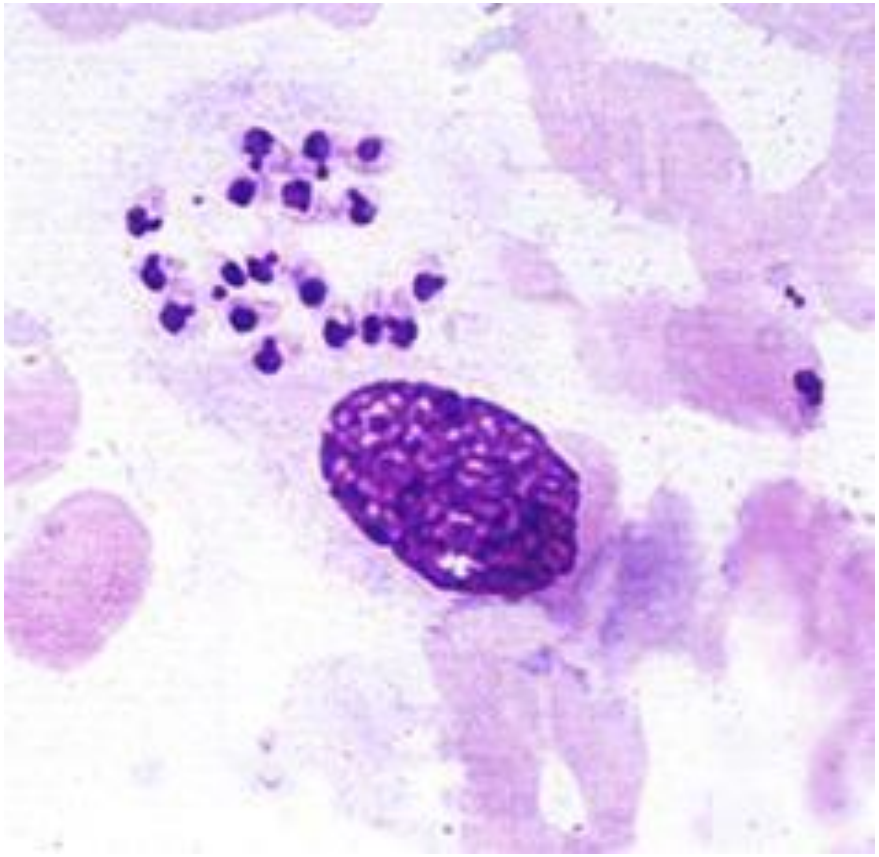

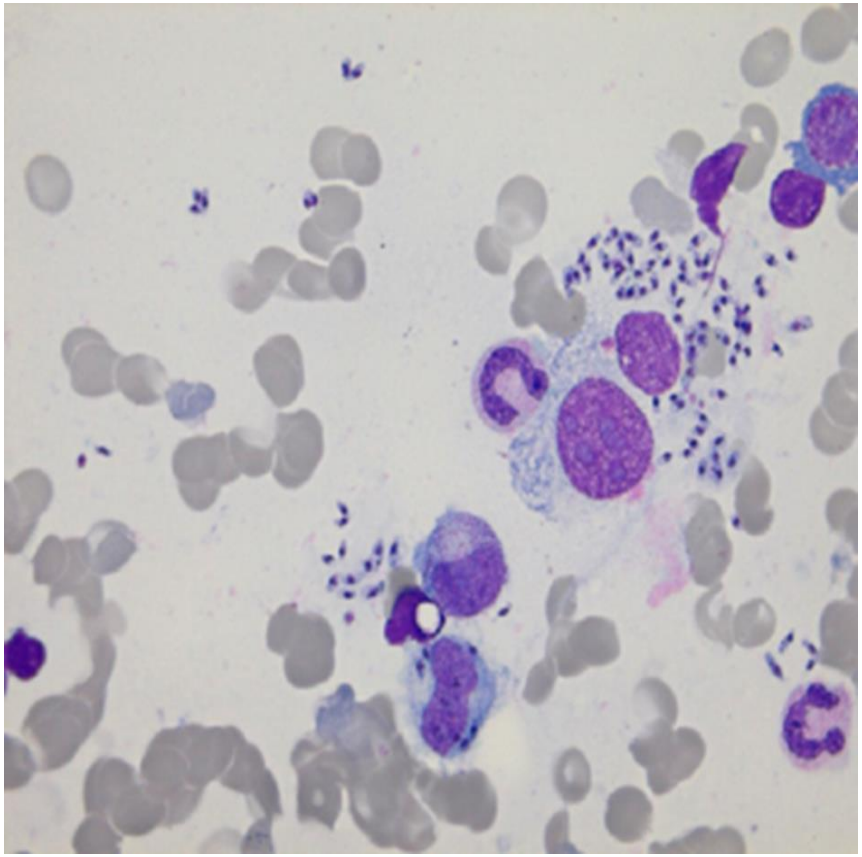

Trophozoite of *Entamoeba histolytica*

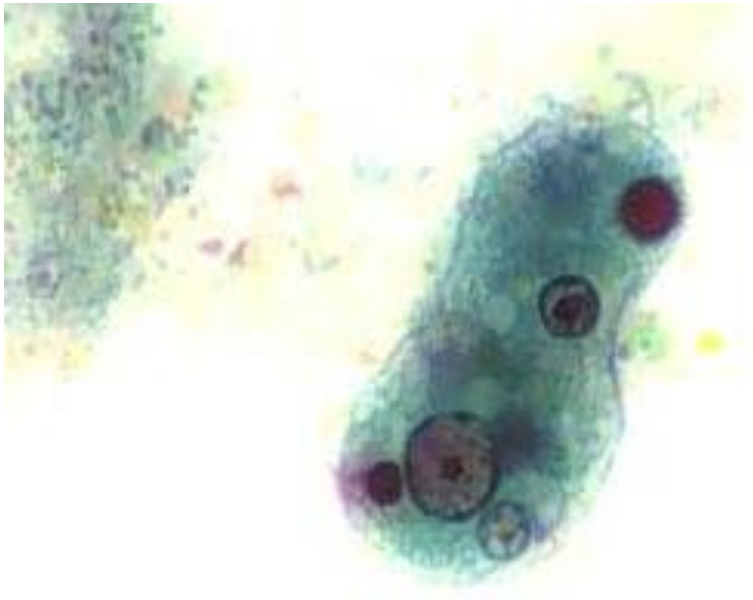

Immature cyst of *Entamoeba histolytica*

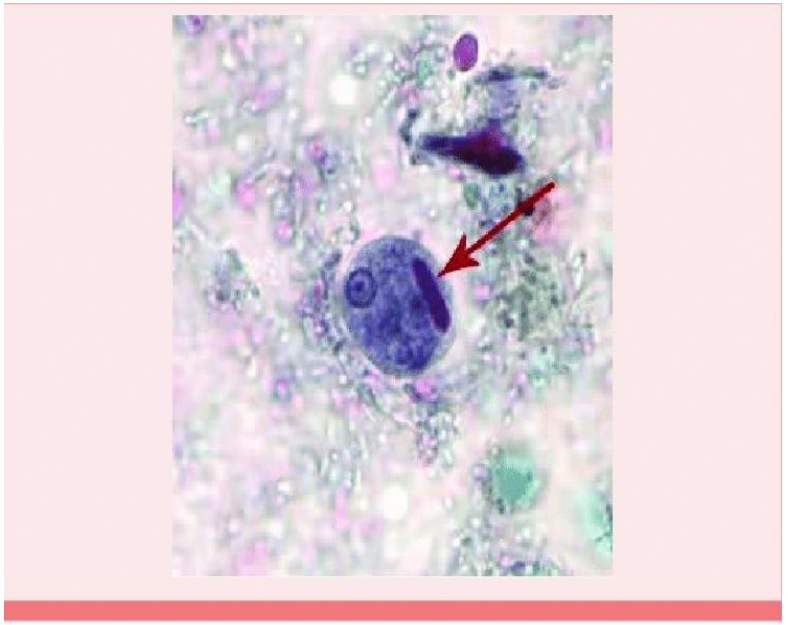

Mature cyst of
Entamoeba histolytica/dispar

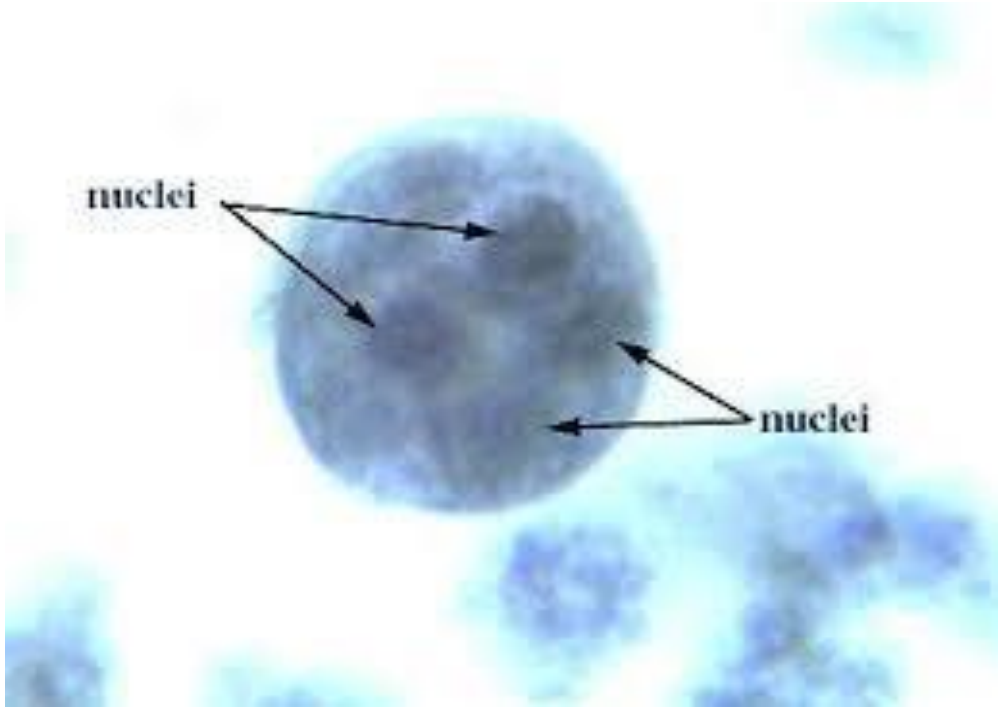

Cyst of

Giardia lamblia

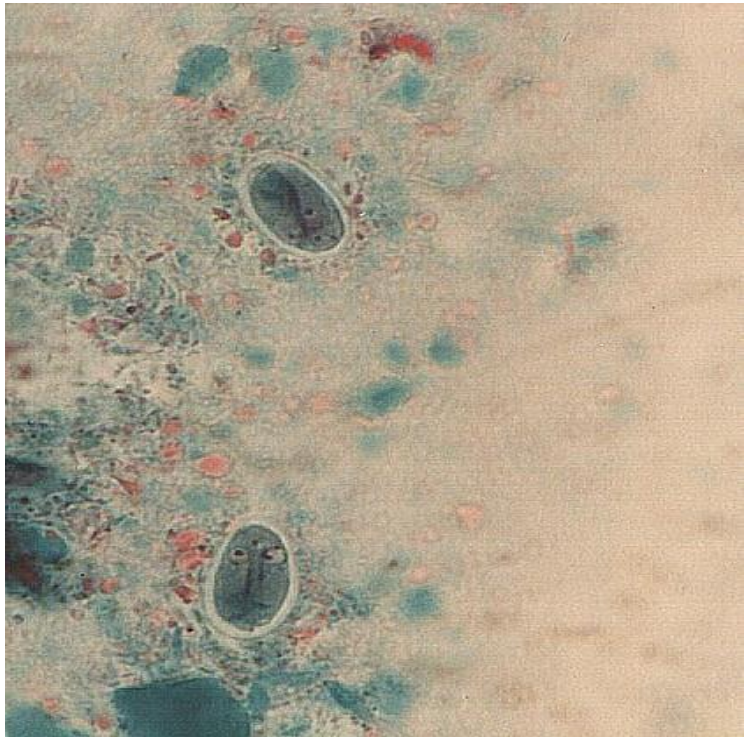

Promastigote of *Leishmania* species